

CASE REPORT

Using Ecosite Elements nanohybrid composite

Case Presented By: Dr Riccardo Ammannato

Step One



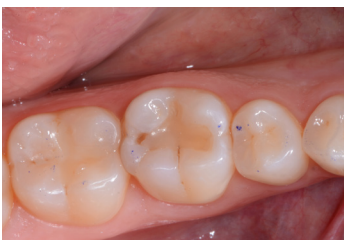

Initial clinical situation regarding 2 lower molars

Step Two



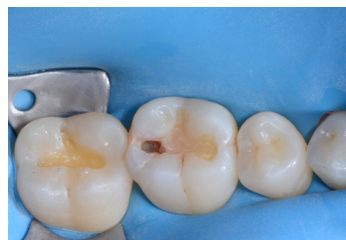

Cavities opening showing decay on the first molar

Step Three



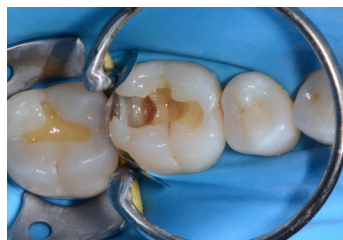

After decay removal a matrix, wedge and ring were placed. An adhesive protocol was also performed

Step Four



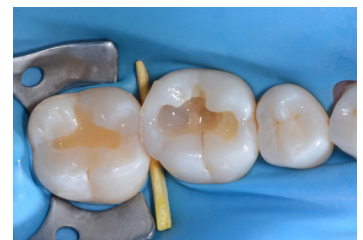

The proximal wall was built using Ecosite Elements - Shade Enamel Light



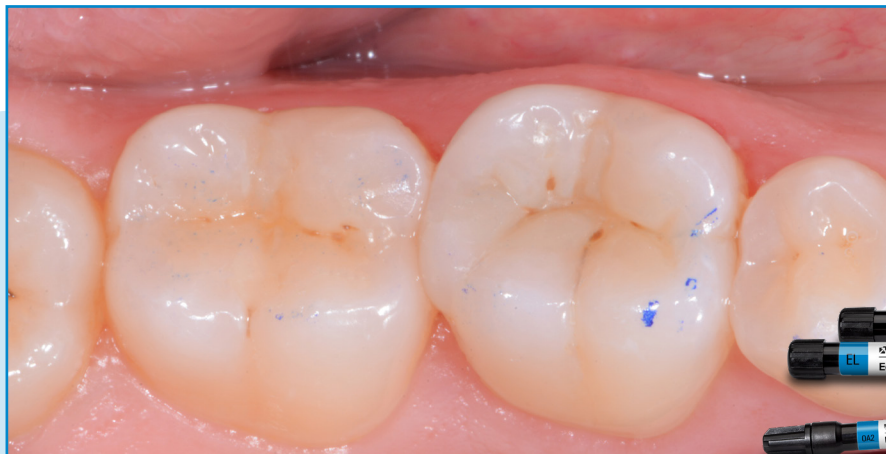

Step Five

Final clinical situation during recall

